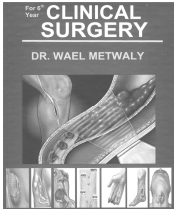
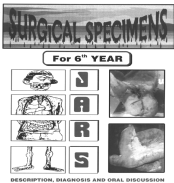


REVISION 5

HEAD & NECK DISORDERS

BY DR. WAEEL METWALY

<p>★ Clinical</p>  <ul style="list-style-type: none"> - Cleft lip & Palate - Parotid gland swellings 	<p>★ Operative</p>  <ul style="list-style-type: none"> - Parotid Abscess
<p>★ Jars</p>  <ul style="list-style-type: none"> - Cancer Tongue - Adamantinoma - Malignant Epulis 	<p>★ X-rays</p>  <ul style="list-style-type: none"> - Submandibular stones. - Parotid Sialography - Sialectasia - Jaw swellings (Odontomas) - Cervical Rib

EXAMS

- A. Anatomy
- B. Written Questions
- C. Cases

A. ANATOMY

2008

➤ Describe anatomy of Anterior triangle of the neck

(5 Marks)

A. WRITTEN QUESTIONS

2001

- Discuss Path., C/P of **Cancer Tongue**

(10 Marks)

2002

- Mention **Pre-cancerous lesions of Tongue**
 ➤ Discuss DD of **Ulcers of Tongue**.
 ➤ Discuss DD of swellings in **Post. Δ of the Neck**

(10 Marks) دور ثانی

(12 Marks)

(12 Marks)

2003

- Discuss DD of swellings in **Post. Δ of the Neck**
 ➤ Discuss DD of **Ulcers of Tongue**

(9 Marks) دور ثانی

(9 Marks) دور ثانی

2004

- Discuss C/P & treatment of **Thoracic Outlet Syndrome**

(20 Marks) دور ثانی

2005

- Discuss Path. & C/P of **Cancer Tongue**

(15 Marks)

2007

- Discuss DD of swellings in **Carotid Δ of the Neck**

(5 Marks)

B. EXPLAIN

THE FOLLOWING STATEMENTS



Q1 : Carcinoma of post. 1/3 of Tongue has a bad prognosis

(2005 – دور اول - 6 Oct.)

- As ① Mainly blood spread .
 ② Consider T4
 ③ Spread directly to U.D.C. L.Ns
 ④ Dysphagia is common so early deterioration

Q2 : Stones of the Parotid salivary gland are rare & less common those of Submandibular salivary gland

(2007 – دور اول - Kasr)

- As ① Submandibular secretion is more viscid .
 ② Submandibular duct lies in the floor of mouth so liable to be blocked by food particles .
 ③ Submandibular gland drainage is inadequate as it ascends upwards .

C. CASES



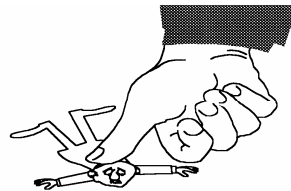

Case [38] (Cancer Parotid)

A 60-year-old woman presented with painful mass with rapid rate of growth at lt. side of mandible the pain is referred to left ear

- a. *What is your provisional diagnosis .*
- b. *What is investigations would you order*
- c. *What is the management*

تحمد الله

GOOD LUCK

Dr. WAEL